Journal Pre-proof

Histologic safety of transcranial focused ultrasound neuromodulation and magnetic resonance acoustic radiation force imaging in rhesus macaques and sheep

Pooja Gaur, Kerriann M. Casey, Jan Kubanek, Ningrui Li, Morteza Mohammadjavadi, Yamil Saenz, Gary H. Glover, Donna M. Bouley, Kim Butts Pauly

PII: S1935-861X(20)30039-5

DOI: https://doi.org/10.1016/j.brs.2020.02.017

Reference: BRS 1673

To appear in: Brain Stimulation

Received Date: 31 May 2019

Revised Date: 15 February 2020

Accepted Date: 17 February 2020

Please cite this article as: Gaur P, Casey KM, Kubanek J, Li N, Mohammadjavadi M, Saenz Y, Glover GH, Bouley DM, Pauly KB, Histologic safety of transcranial focused ultrasound neuromodulation and magnetic resonance acoustic radiation force imaging in rhesus macaques and sheep, *Brain Stimulation*, https://doi.org/10.1016/j.brs.2020.02.017.

This is a PDF file of an article that has undergone enhancements after acceptance, such as the addition of a cover page and metadata, and formatting for readability, but it is not yet the definitive version of record. This version will undergo additional copyediting, typesetting and review before it is published in its final form, but we are providing this version to give early visibility of the article. Please note that, during the production process, errors may be discovered which could affect the content, and all legal disclaimers that apply to the journal pertain.

© 2020 The Author(s). Published by Elsevier Inc.

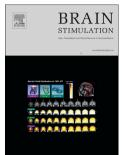

Histologic safety of transcranial focused ultrasound neuromodulation and magnetic resonance acoustic radiation force imaging in rhesus macaques and sheep

- Pooja Gaur^{1,*}, Kerriann M. Casey², Jan Kubanek³, Ningrui Li⁴, Morteza Mohammadjavadi¹, Yamil
 Saenz¹, Gary H. Glover¹, Donna M. Bouley², and Kim Butts Pauly¹
- ⁶ ¹Department of Radiology, Stanford University, Stanford, CA ²Department of Comparative
- 7 Medicine, Stanford University, Stanford, CA ³Department of Biomedical Engineering, University of
- 8 Utah, Salt Lake City, UT ⁴Department of Electrical Engineering, Stanford University, Stanford, CA

9 Abstract

10 Background: Neuromodulation by transcranial focused ultrasound (FUS) offers the potential to

- 11 non-invasively treat specific brain regions, with treatment location verified by magnetic
- 12 resonance acoustic radiation force imaging (MR-ARFI).
- 13 **Objective:** To investigate the safety of these methods prior to widespread clinical use, we
- report histologic findings in two large animal models following FUS neuromodulation and MR-ARFI.
- 16 Methods: Two rhesus macaques and thirteen Dorset sheep were studied. FUS
- 17 neuromodulation was targeted to the primary visual cortex in rhesus macaques and to
- 18 subcortical locations, verified by MR-ARFI, in eleven sheep. Both rhesus macaques and five
- 19 sheep received a single FUS session, whereas six sheep received repeated sessions three to six
- 20 days apart. The remaining two control sheep did not receive ultrasound but otherwise
- 21 underwent the same anesthetic and MRI procedures as the eleven experimental sheep.
- 22 Hematoxylin and eosin-stained sections of brain tissue (harvested zero to eleven days following
- 23 FUS) were evaluated for tissue damage at FUS and control locations as well as tissue within the
- 24 path of the FUS beam. TUNEL staining was used to evaluate for the presence of apoptosis in
- 25 sheep receiving high dose FUS.
- 26 **Results:** No FUS-related pre-mortem histologic findings were observed in the rhesus macaques
- 27 or in any of the examined sheep. Extravascular red blood cells (RBCs) were present within the
- 28 meninges of all sheep, regardless of treatment group. Similarly, small aggregates of perivascular
- 29 RBCs were rarely noted in non-target regions of neural parenchyma of FUS-treated (8/11) and
- 30 untreated (2/2) sheep. However, no concurrent histologic abnormalities were observed,
- 31 consistent with RBC extravasation occurring as post-mortem artifact following brain extraction.
- 32 Sheep within the high dose FUS group were TUNEL-negative at the targeted site of FUS.
- 33 **Conclusions:** The absence of FUS-related histologic findings suggests that the neuromodulation
- 34 and MR-ARFI protocols evaluated do not cause tissue damage.

Keywords: focused ultrasound, neuromodulation, magnetic resonance acoustic radiation forceimaging, safety

1 Introduction

- 2 Transcranial focused ultrasound (FUS) delivers targeted ultrasound energy to specific brain
- 3 regions without damaging intervening tissue or requiring skull removal (Martin and Werner
- 4 2013; Lipsman et al. 2014). Importantly, transcranial FUS avoids the risks associated with
- 5 invasive procedures (*e.g.*, bleeding, infection) while maintaining high spatial resolution and the
- 6 ability to reach subcortical targets, which limit other neurosurgical and neurostimulatory
- 7 methods.
- 8 A potentially transformative application of transcranial FUS is neuromodulation, which is
- 9 thought to be a noninvasive method to explore brain function and circuitry (Tyler, Lani, and
- 10 Hwang 2018). Neuromodulation uses short bursts of low intensity ultrasound to excite or
- 11 inhibit neural activity and can be targeted to subcortical structures at the scale of a few
- 12 millimeters, which cannot be achieved by other noninvasive neuromodulation modalities such
- as transcranial magnetic or electrical stimulation (Monti et al. 2016; Naor, Krupa, and Shoham
- 14 2016; Fomenko et al. 2018). This could enable functional mapping of small nuclei for treatment
- 15 targeting and for advancing neuroscience, and offer a possible treatment for neurological
- 16 conditions (Kubanek 2018).
- 17 Human studies of FUS neuromodulation of cortical and subcortical regions have not led to
- 18 detectable tissue changes on post-session MRI or behavioral deficits (Hameroff et al. 2013; Lee
- 19 et al. 2015; W. Lee, Kim, et al. 2016; Legon et al. 2014; Legon, Ai, et al. 2018; Legon, Bansal, et
- al. 2018). As summarized in a recent review of FUS neuromodulation, fourteen out of fifteen
- 21 animal publications showed no abnormal histologic findings (Blackmore et al. 2019). Included in
- the fourteen studies were two large animal studies, one in pigs (Dallapiazza et al. 2017) and one
- 23 in macaques (Verhagen et al. 2019), which found no tissue damage resulting from FUS
- 24 neuromodulation. However, one study in sheep raised concerns of microhemorrhage after
- 25 exposure to prolonged, repetitive FUS neuromodulation (W. Lee, Lee, et al. 2016). Thus, the
- 26 first purpose of this work was to ascertain whether neuromodulation poses a risk of tissue
- 27 microhemorrhage in sheep as suggested by Lee *et al.*, with the addition of controls not treated
- 28 with FUS, and in rhesus macaques.
- 29 In addition, FUS neuromodulation is aided by confirmation of FUS targeting in the brain. MR
- 30 acoustic radiation force imaging (MR-ARFI) uses a series of very short FUS bursts at higher
- 31 intensity to visualize the ultrasound focal spot *in situ*. The ultrasound pulses slightly displace
- 32 tissue which, in synchrony with MRI, can be detected as a shift in image phase (McDannold and
- 33 Maier 2008). This phase shift is proportional to the ultrasound intensity applied, and therefore
- 34 can provide a non-invasive metric of the intensity delivered at the focal spot. MR-ARFI can also
- 35 be used to assess and compensate for distortion of the ultrasound through the skull. Proposed
- 36 clinical applications of MR-ARFI include validation of treatment targeting (Holbrook et al. 2011;
- Auboiroux et al. 2012), optimization of transducer focusing through the skull (Larrat et al. 2009;
- 38 Marsac et al. 2012; Vyas, Kaye, and Pauly 2014), and assessment of tissue changes during
- 39 treatment (McDannold and Maier 2008; Holbrook et al. 2010; Bitton et al. 2012).

- 1 Almost no assessments of MR-ARFI safety have been reported. Two reports of *in vivo* MR-ARFI
- 2 in the body, one in rabbits (Huang et al. 2009) and one in pigs (Holbrook et al. 2011), have been
- 3 published but did not discuss safety. One study involving transcranial MR-ARFI in two macaques
- 4 has been published, but did not include histology (Chaplin et al. 2019). To our knowledge, the
- 5 only report of MR-ARFI safety is from a study that investigated histology after transcranial MR-
- 6 ARFI in one rodent, in which no tissue damage was observed (Larrat et al. 2009). The second
- 7 purpose of this work was to assess tissue safety in a controlled study of transcranial MR-ARFI in
- 8 sheep.
- 9 We evaluate histology in brain tissue following FUS neuromodulation in the visual cortex of
- 10 rhesus macaques, and following neuromodulation and MR-ARFI in subcortical brain regions in
- 11 sheep. The sheep histology includes a treatment control group in which no FUS was applied,
- 12 and internal controls from hemispheres not treated with FUS. Our neuromodulation protocols
- 13 included a component similar to those used in human studies, and to those evaluated by Lee
- and colleagues. We also investigated a broader range of intensity values and repeated number
- of FUS bursts, exceeding those values typically used in human protocols as well as those used in
- 16 the study by Lee *et al*. Our findings provide important information for subsequent studies
- 17 involving FUS neuromodulation or MR-ARFI.

18 Materials and Methods

- 19 All animal experiments were performed with institutional approval from the Stanford University
- 20 Administrative Panel on Laboratory Animal Care.

21 Rhesus macaque study

- 22 Two 4-year-old adult male rhesus macaques (4.6 kg and 4.8 kg) were acquired from the
- 23 Wisconsin National Primate Research Center in November 2016. Both non-human primates
- 24 (NHP-1 and NHP-2) were clinically healthy on physical examination and were seronegative for
- 25 the following pathogens: *Mycobacterium tuberculosis*, simian immunodeficiency virus, and
- simian T-lymphotrophic virus type 1 and 2. One animal was seropositive for simian retrovirus.
- 27 Animals were housed in indoor caging and maintained on a 12:12 hr light:dark cycle in an
- 28 AAALAC-accredited facility. Animals were fed a commercial primate diet (Teklad Global 20%
- 29 Protein Primate Diet 2050, Envigo, Madison, WI) supplemented with fresh produce, and had
- 30 unrestricted access to water. Figure 1(a) summarizes study characteristics.
- 31 Anesthesia and preparation
- 32 Both animals were sedated with ketamine (4 mg/kg, intramuscularly) and dexmedetomidine
- 33 (0.02 mg/kg, intramuscularly) and anesthetized with 2-3% isoflurane throughout the FUS
- 34 procedure. The hair was shaved from the back of the head prior to transducer placement.

1 Focused ultrasound

2 A single-element, 270 kHz focused ultrasound transducer fitted with an agar-filled cone was

3 positioned at the back of the head and coupled with degassed ultrasound gel as illustrated in

4 Fig. 1(b) (H-115, Sonic Concepts, Bothell, WA).

5 FUS was targeted to four regions in the visual cortex as shown in Fig. 1(c). A coupling cone was

6 used such that the ultrasound focus was positioned at the surface of the brain (5 cm length

7 from transducer). The focal pressure half-width was approximately 17 mm in the axial direction

8 and 6 mm in the lateral direction. The lower two focal spot locations were placed 2 mm above

9 the center of the inion and spaced bilaterally by 15 mm (NHP-1) and 20 mm (NHP-2). The upper
10 two focal spot locations were located directly above at 10 mm (NHP-1) or 15 mm (NHP-2).

11 FUS was applied in 300 ms pulsed (50% duty cycle) bursts occurring every 1 s for a total of 500

12 stimuli, as illustrated in Fig. 1(d). One 8.3 min FUS trial (comprising 500 FUS bursts) was applied

13 to each of the four neuromodulation locations. Free-field stimulus pressure levels

14 corresponded to 0.5, 1, 2, and 4 MPa as measured in a water tank by fiberoptic hydrophone

15 (Precision Acoustics, Dorset, UK), in order to sample a range of values. *In situ* intensity was

16 estimated after assuming approximately 40% pressure loss through the macaque skull, based

17 on reports from a previous study (Deffieux et al. 2013). One spatial peak-temporal average

18 intensity (I_{SPTA}) level was applied per location, with estimated *in situ* values of 0.4 (top) and 1.6

19 (bottom) W/cm² on the right hemisphere and 6.4 (top) and 25.8 (bottom) W/cm² on the left

20 hemisphere, as illustrated in Fig. 1(c).

21 Fixation and histopathology

Thirty minutes following FUS, the animals were anesthetized to a surgical plane with 5% isoflurane and initially perfused with 0.25-0.5 liters of saline. Next, the macaques were

24 perfused with 4 liters of 3.5% to 4% paraformaldehyde in 0.1 M phosphate buffer at high

25 pressure for 2-3 minutes (2 liters) and at low pressure (2 liters) for one hour. Lastly, they were

26 perfused with 1-1.25 liters each of 10%, 20%, and 30% sucrose solutions at high pressure for

27 cryoprotection. The skull was removed using an autopsy saw (Shandon, ThermoFisher Scientific,

No. 10000) and the brain was extracted. The primary visual cortex was segmented from the

29 remaining cortex by making a coronal cut 2 mm posterior to the lunate sulcus. Brains were then

30 immersion-fixed in 10% neutral buffered formalin for 7-10 days. Formalin-fixed tissues were

31 then processed routinely, embedded in paraffin, sectioned at 7 μ m, and stained with

32 hematoxylin and eosin (H&E). Three coronal tissue sections were obtained from each

33 hemisphere of the visual cortex, resulting in six total sections per macaque (Fig. 1(c)). Each pair

of left and right sections captured a cross-section of all four focal spot beams and covered the

35 full extent of each hemisphere. The first two section pairs were obtained near the surface of

the brain, in the region of the focal peak, spaced about 4 mm apart. The third section pair was

37 located about 3 mm beyond the half-max intensity of the focus, at an approximate depth of 2

38 cm from the cortical surface. Slides were blindly reviewed by a board-certified veterinary

39 pathologist (DB) for the presence of necrosis, apoptosis, edema, hemorrhage, inflammation,

40 and neuropil rarefaction.

1 Sheep study

- 2 Thirteen male Dorset sheep weighing 22 to 36 kg were included in the study. Eleven underwent
- 3 transcranial FUS. Two animals did not receive ultrasound but otherwise underwent the same
- 4 experimental procedures.
- 5 Sheep were divided into FUS (n=11) and control (n=2) study groups. Animals that received FUS
- 6 were subdivided into four groups as follows: acute (n=2; euthanized zero days after FUS study),
- 7 delayed (n=3; euthanized four to seven days after FUS study), repeated (n=3; underwent FUS
- 8 again three to six days after the first FUS session, and euthanized four days after the last FUS
- 9 study), and high dose (n=3; received multiple FUS sessions with prolonged application of FUS on
- 10 the last day of study, and euthanized four days later). Both sheep in the control group
- 11 underwent multiple days of MRI study. The two sheep in the acute FUS group and one sheep in
- 12 the delayed FUS group also underwent MRI study on one or more days prior to the FUS session.
- 13 Study characteristics are summarized in Fig. 2(a).
- 14 Anesthesia and preparation
- 15 Sheep were fasted for 24 hours prior to the study and then sedated with tiletamine and
- 16 zolazepam (Telazol, Lederele Parenterals, Carolina, Puerto Rico) at 4 mg/kg, intramuscularly.
- 17 Anesthesia was induced with a combination of 3% isoflurane in oxygen delivered by facemask
- and telazol in a continuous rate of infusion. All animals were orotracheally intubated and
- anesthesia was maintained with 1% to 3% isoflurane in oxygen with MRI conditional mechanical
- 20 ventilation (Omni-Vent Series D, Allied Healthcare Products, St. Louis, MO) to maintain end-
- 21 tidal carbon dioxide between 35 mm Hg and 45 mm Hg. Stomach tubes were placed after
- 22 intubation to resolve gaseous distension and prevent regurgitation. Venous and arterial
- 23 catheters were placed percutaneously for drug and fluid administration and blood pressure
- 24 monitoring. Lactated Ringer's solution (Abbott Laboratories, Abbott Park, IL) was administered
- intravenously at approximately 10 mL/kg/hr throughout anesthesia. The top of the head was
- shaved and treated with a depilatory cream for hair removal.
- 27 Physiological monitoring
- 28 Serial samples of hematocrit and arterial blood gases were taken from the auricular arterial
- 29 catheter. Blood gas samples were analyzed immediately on a calibrated blood gas analyzer (i-
- 30 STAT, Abbott Point of Care, East Windsor, NJ). Pulse oximetry measurements and capnography
- 31 were performed continuously during anesthesia (Expression MR400, Philips Healthcare, Vantaa,
- 32 Finland).
- 33 MR-guided focused ultrasound
- 34 MR-guided focused ultrasound studies were conducted using a 1024 element, 550 kHz focused
- 35 ultrasound transducer fitted with a membrane containing chilled, degassed water (ExAblate
- 36 2100, Insightec Ltd., Haifa, Israel). The transducer was positioned above the head with
- 37 degassed ultrasound gel for acoustic coupling (Fig. 2(b)).

- 1 Acoustic coupling and focal spot location were verified by MR-ARFI in the eleven sheep that
- 2 underwent transcranial FUS. Figure 2(d) illustrates the MR-ARFI protocol in which FUS was on
- 3 for 16 ms bursts within a 500 ms window (corresponding to the MR repetition time) over a
- 4 period of 1.2 min. Each application of MR-ARFI comprised 128 FUS bursts. Figure 2(e-g)
- 5 illustrates neuromodulation protocols, in which FUS was on for 200-300 ms bursts every 1 s
- 6 with continuous wave (Fig. 2(f)) or pulsed (50% duty cycle) ultrasound (Fig. 2(e,g)). Each
- 7 neuromodulation application comprised 120 (Fig. 2(e)) or 600 FUS bursts (Fig. 2(f,g)) over a
- 8 period of 6 (Fig. 2(e)) or 20 minutes (Fig. 2(f,g)). The protocols applied for each sheep are
- 9 reported in Fig. 2(a). FUS pulse timing was controlled by Eprime scripts (Psychology Software
- 10 Tools, Pittsburgh, PA).
- 11 Multiple MR-ARFI and neuromodulation trials were administered consecutively to investigate
- 12 the safety of repeated FUS sonications. The within-session timing of FUS application is
- 13 illustrated in Fig. 3 for each sheep. Applied acoustic powers ranged from 127.5-195.5 W for MR-
- 14 ARFI and 2-34 W for neuromodulation, and are summarized in Fig. 4(a) and Fig. 4(d),
- 15 respectively, for each sheep. Neuromodulation acoustic powers were selected to result in at
- 16 least 5.7 W/cm² I_{SPTA} in situ, to replicate acoustic intensities applied in a study which reported
- 17 tissue damage in sheep (W. Lee, Lee, et al. 2016), but to also include a broader intensity range
- 18 to evaluate potential effects at higher levels.
- 19 MR-ARFI and neuromodulation were targeted to 1-6 and 1-4 subcortical locations, respectively.
- 20 The neuromodulation study measured visual evoked potentials using scalp electrodes in
- 21 response to external stimulation (flashing lights) as well as during focused ultrasound
- sonication targeted to the visual pathway (lateral geniculate nucleus), the results of which are
- 23 presented elsewhere (Mohammadjavadi et al. 2019). The lateral geniculate nucleus was a
- 24 common neuromodulation location for all sheep, with additional focal spots typically located in
- 25 planes approximately 10, 15, and 20 mm rostral and 10 mm caudal to the lateral geniculate
- 26 nucleus. The focal pressure half-width was approximately 20 mm in the axial direction and 3.5
- 27 mm in the lateral direction. Figure 2(c) shows an example of targeted focal spot locations
- 28 (sheep 9). The total number of FUS bursts applied to each targeted location are illustrated for
- 29 MR-ARFI in Fig. 4(g) and for neuromodulation in Fig. 4(h), for each sheep. For the sheep in the
- 30 repeated and high dose FUS groups, FUS locations were revisited for MR-ARFI and
- 31 neuromodulation on multiple days. Two sheep had locations that were targeted both for MR-
- 32 ARFI and neuromodulation on alternate days (two locations for sheep 8 and one location for
- 33 sheep 9). Additionally, the three sheep in the high dose group each had one location that
- 34 received MR-ARFI and neuromodulation during the same session. At the conclusion of the
- 35 study, a high number of consecutive MR-ARFI repetitions were targeted to a single location in
- 36 the high dose group, bringing the total number of MR-ARFI repetitions to 25, 44, and 70 at a
- single location (sheep 11, 12, and 13, respectively). Target locations were in the left hemisphere
 for acute and delayed groups, and bilateral for the repeated and high dose FUS groups.
- 39 MR imaging

40 MR-guided focused ultrasound studies were performed at 3T (Signa Excite, GE Healthcare,

41 Milwaukee, WI) using a quadrature head coil. A high resolution T2-weighted sequence was

- 1 acquired for treatment planning with 2.5 s repetition time, 72 ms echo time, 22 cm isotropic
- 2 field of view, and 256×192 acquisition matrix. MR-ARFI was performed using a spin echo
- 3 sequence with repeated bipolar motion encoding gradients, 2DFT readout, 500 ms repetition
- 4 time, 39 ms echo time, $20 \times 20 \times 0.7$ cm³ field of view, and 256×128 acquisition matrix (Bitton et
- al. 2012). Focused ultrasound application spanned from the second lobe of the first bipolar
- 6 through the first lobe of the second bipolar motion encoding gradient. Images of the focal spot
- 7 encoded by MR-ARFI were calculated by complex phase difference of two acquisitions with
- 8 alternating motion encoding gradient polarities.
- 9 Histopathology and TUNEL
- 10 Animals were euthanized with a barbiturate overdose of 1 ml per 10 pounds of body weight of
- euthanasia solution (390 mg/mL pentobarbital and 50 mg/kg phenytoin, Virbac, St Louis, MO).
- 12 Cardiac arrest was confirmed by auscultation. Skulls were removed via an autopsy saw
- 13 (Shandon, ThermoFisher Scientific, No. 10000) and brains were extracted and immersion-fixed
- 14 in 10% neutral buffered formalin for at least 10 days. Following fixation, the entirety of the
- 15 brain was sectioned at approximately 3 mm intervals in the coronal plane. Brain regions were
- 16 selected for histologic evaluation based on gross tissue comparison to MRI locations of FUS
- 17 targets. Coronal tissue sections included the FUS target and all tissue dorsal to this region (to
- 18 evaluate for potential cortical effects from skull heating and any effects within the FUS beam
- 19 path). Additional tissue sections at distances of +/- 3 mm from FUS targets were evaluated
- histologically (Fig. 2(c)). Tissue sections were also evaluated from contralateral, untreated
 hemispheres of acute and delayed FUS groups (internal controls). In control sheep, tissue
- hemispheres of acute and delayed FUS groups (internal controls). In control sheep, tissue
 sections were taken from the left and right hemispheres in locations anatomically similar to the
- FUS group. Formalin-fixed tissues were processed routinely, embedded in paraffin, sectioned at
- $5 \,\mu$ m, and stained with H&E. Slides were blindly reviewed by a board-certified veterinary
- 25 pathologist (KMC). Particular attention was paid to the presence or absence of hemorrhage, as
- 26 well as pre-mortem tissue responses to damage (*i.e.*, necrosis, red blood cell engulfment
- 27 (erythrophagocytosis), and intracellular red blood cell breakdown (hemosiderin-laden
- 28 macrophages)). Additionally, terminal deoxynucleotidyl transferase-mediated dUTP-biotin nick
- 29 end labeling (TUNEL) staining (ApopTag kit; Millipore, Temecula, CA) was performed according
- 30 to manufacturer's instruction on tissue sections corresponding to locations receiving the
- 31 highest number of MR-ARFI repetitions from sheep in the high dose group.
- 32 Hydrophone measurements
- 33 *Ex vivo* skull caps from each sheep were degassed and placed in front of the focused ultrasound
- 34 transducer array in a tank with degassed water. A fiberoptic hydrophone was positioned at the
- 35 ultrasound focus to measure peak negative pressure transmitted through each skull cap to
- 36 obtain an *in situ* intensity estimate for each acoustic power level applied *in vivo* (Precision
- 37 Acoustics, Dorset, UK).

1 Results

2 Rhesus macaque study

- 3 Histopathology
- 4 Post-mortem examination of the extracted brain tissue did not reveal any macroscopic damage.
- 5 A total of 12 H&E slides of brain tissue were evaluated: six slides, sampling left and right
- 6 hemispheres, from two macaques. Histologic evaluation of tissue containing the focused
- 7 ultrasound beam path from the four targeted locations did not show any evidence of damage in
- 8 either macaque (Fig. S1). Specifically evaluated parameters included necrosis, apoptosis,
- 9 edema, hemorrhage, inflammation, and neuropil rarefaction. Red blood cell extravasation could
- 10 not be evaluated as these animals were perfused (*i.e.*, exsanguinated) prior to histologic
- 11 examination.

12 Sheep study

- 13 Estimates of *in situ* ultrasound intensity were obtained based on hydrophone measurements of
- 14 pressure transmitted through each *ex vivo* skull cap. The acoustic power levels applied during
- 15 the study corresponded to *in situ* peak pressure estimates of 1.7-3.6 MPa for MR-ARFI (Fig.
- 16 4(b)) and 0.25-0.9 MPa for neuromodulation (Fig. 4(e)), and *in situ* I_{SPTA} estimates ranging from
- 17 5.6-26.5 W/cm² for MR-ARFI (Fig. 4(c)) and 0.6-13.8 W/cm² for neuromodulation (Fig. 4(f)).
- 18 The number of FUS bursts applied to each location are stratified by the estimated *in situ* peak
- 19 pressure and intensity of the sonication as shown in Fig. 5 for MR-ARFI and neuromodulation.
- 20 Observations at multiple locations of the same number of bursts and estimated pressure or
- 21 intensity are indicated by the color scale. High peak pressure values for MR-ARFI sonications
- 22 were applied for short durations of 16 ms within the pulse repetition period, resulting in
- 23 temporal average intensities that were similar to or slightly higher than the neuromodulation
- 24 I_{SPTA} estimates, despite much lower neuromodulation peak pressures. In all sheep, transcranial
- 25 FUS was confirmed by visualization of the focal spot by MR-ARFI with targeting to at least one
- subcortical location (Fig 6).

27 Histopathology

- 28 Overall, a total of 183 H&E slides of brain tissue from 13 sheep were evaluated for histologic
- 29 damage. Of these, 128/183 received direct FUS exposure (sampled at the focal spot location
- 30 and/or 3 mm rostral/caudal), 19/183 were internal controls (*i.e.*, contralateral hemisphere to
- that which received FUS), and 36/183 were experimental controls (*i.e.*, no FUS to either
- 32 hemisphere). Overall, no FUS-related pre-mortem histologic findings were noted in any of the
- 33 examined slides. Figure 7 summarizes the frequency of post-mortem histologic findings across
- 34 study groups. The presence of each finding is reported for each hemisphere, where green boxes
- 35 outline hemispheres that received FUS. The color scale represents the percentage of H&E slides
- 36 that were positive for each histologic feature.

- 1 Histologic findings were limited to post-mortem red blood cell extravasation (meningeal or
- 2 parenchymal) following brain extraction. Red blood cell extravasation was never observed at
- 3 the precise sites of FUS targets. When present, parenchymal post-mortem red blood cell
- 4 extravasations were randomly distributed within tissues distant to the FUS target. The number
- 5 of incidences (foci) of scattered red blood cell extravasation in the parenchyma was quantified
- 6 for each tissue section (Fig. 8). Our results suggest the rate of parenchymal red blood cell
- 7 extravasation did not increase with FUS, but equivalence tests between FUS and control
- 8 sections were not statistically significant. We performed a cluster-adjusted logistic regression
- 9 and found the risk of red blood cell extravasation in the meninges is equivalent within +/- 10%
- 10 with p<0.05 between FUS treated and untreated tissue sections.
- 11 Acute FUS group
- 12 Histologically, sheep euthanized less than 24 hours (n=2) following MRI and FUS exhibited red
- 13 blood cell extravasation within the meninges (2/2) as well as rare perivascular red blood cells
- 14 within neural parenchyma (2/2), regardless of hemispheric location (left vs right) and FUS
- application (Fig. 9(a,b,h,i)). No concurrent pre-mortem histologic findings (*i.e.*, necrosis, red
- 16 blood cell engulfment (erythrophagocytosis), and intracellular red blood cell breakdown
- 17 (hemosiderin-laden macrophages)) were noted in areas of red blood cell extravasation.
- 18 However, acute hemorrhage can be histologically indistinguishable from post-mortem red
- 19 blood cell extravasation (Finnie 2016). Thus, a delayed euthanasia timepoint was established to
- 20 confirm that red blood cell extravasation was indeed a post-mortem tissue extraction artifact
- 21 rather than true pre-mortem hemorrhage.
- 22 Delayed FUS group
- 23 In order to confirm that extravascular red blood cells seen in the acute FUS group reflected
- 24 artifact following post-mortem tissue extraction, a delayed euthanasia timepoint was
- established (4- to 7-days post-FUS). In general, approximately 2- to 4-days following meningeal
- 26 (or subarachnoid) hemorrhage, a normal response to hemorrhage should include
- 27 erythrophagocytosis, while hemosiderin-laden macrophages are typically seen around 6- to 7-
- 28 days post-hemorrhage (Finnie 2016; Rao et al. 2016). In our study, sheep euthanized 96-168
- 29 hours following MRI and FUS exhibited extravascular red blood cells within the meninges (3/3)
- 30 and rare extravascular red blood cells within neural parenchyma (2/3), regardless of
- 31 hemispheric location (left vs right) and FUS application (Fig. 9(c,d,j,k)). Furthermore, at 96-168
- 32 hours following FUS, there was still no evidence of concurrent histologic abnormalities (such as
- 33 those listed above) in regions of red blood cell extravasation.
- 34 Repeated FUS group
- 35 Tissue from sheep treated with FUS over multiple days exhibited extravascular red blood cells
- 36 within the meninges (3/3) similar to the other groups. Occasional perivascular red blood cells
- 37 were observed bilaterally within the neural parenchyma for one sheep (sheep 10; Fig. 9(e,l)).
- 38 No other concurrent pre-mortem histologic findings (*i.e.*, necrosis, macrophage infiltration, red
- 39 blood cell engulfment (erythrophagocytosis), and intracellular red blood cell breakdown
- 40 (hemosiderin-laden macrophages)) were observed.

1 High dose FUS group

- 2 Sheep in the high dose group received prolonged consecutive MR-ARFI sonication to a single
- 3 location on the last day of study, with the total number of MR-ARFI applications at the high
- 4 dose location (25, 44, and 70 repetitions for sheep 11, 12, and 13, respectively) greatly
- 5 exceeding the highest number of repetitions applied within the other FUS groups (8 repetitions
- 6 for sheep 10). Neuromodulation sonications were similar to those applied in the other FUS
- 7 groups. As with sheep in other groups, extravascular red blood cells were noted in the
- 8 meninges (3/3) and rarely in parenchyma (3/3) (Fig. 9(f,m)). No other histologic findings
- 9 accompanied extravascular red blood cells. Additionally, no histologic findings were observed at
- 10 the high dose location or other locations targeted with FUS in any sheep. TUNEL results confirm
- 11 no evidence of apoptosis at the high dose location for all three sheep (Fig. S2).

12 Control group

- 13 Control animals that only underwent the MRI procedure (*i.e.*, no FUS) also exhibited red blood
- 14 cell extravasation within the meninges (2/2) and rarely within neural parenchyma (2/2) (Fig.
- 15 9(g,n)). As with sheep that underwent FUS, no evidence of concurrent pre-mortem histologic
- 16 findings (*i.e.*, necrosis, macrophage infiltration, red blood cell engulfment
- 17 (erythrophagocytosis), and intracellular red blood cell breakdown (hemosiderin-laden
- 18 macrophages)) was observed in areas of red blood cell extravasation.

19 Discussion

- 20 The results of this study suggest that the transcranial MR-ARFI and neuromodulation FUS
- 21 protocols evaluated did not result in histologic tissue damage. No histologic abnormalities were
- 22 observed at the site of FUS targets in either rhesus macaques or sheep, although post-mortem
- 23 parenchymal red blood cell extravasation was observed in other brain regions of sheep tissue
- 24 sections (*i.e.*, away from the focal spot).
- 25 Histologic findings were similar in both FUS treated and untreated hemispheres, as well as in
- 26 control groups. Tissue sections from all sheep exhibited red blood cell extravasation in the
- 27 meninges regardless of FUS application, treated hemisphere, or survival time (Fig 7). Through
- the process of post-mortem skull removal, meningeal blood vessels (*e.g.*, dural) are frequently
- 29 ruptured resulting in the observed meningeal red blood cell extravasation. Furthermore,
- 30 vibrations during extraction are strong enough to result in rare extravasations of red blood cells
- 31 from parenchymal vessels. Multiple sections from both FUS (treated and untreated
- 32 hemispheres) and control groups exhibited perivascular red blood cell extravasation in cortical
- tissue regions separate from those identified as FUS targets (Fig 8). No macrophage infiltration,
- 34 erythrophagocytosis, hemosiderin-laden macrophages, tissue necrosis, or other indicators of
- 35 tissue reactivity to damage were observed (Fig. 7), confirming post-mortem artifact.
- 36 Selecting appropriate euthanasia time points is crucial to interpreting histologic findings. At
- 37 time points less than 24 hours, true small volume hemorrhage can be indistinguishable from
- tissue damage incurred during post-mortem brain extraction (Maxie 2007). Following 72 hours,

- 1 true pre-mortem hemorrhage should exhibit concurrent macrophage infiltration,
- 2 erythrophagocytosis, and/or hemosiderin-laden macrophages (Rao et al. 2016). The absence of
- 3 this expected tissue reactivity within our sheep cohort confirm that meningeal and
- 4 extravascular red blood cells seen across both hemispheres and experimental groups were
- 5 artifact due to post-mortem tissue extraction.
- 6 We evaluated *in situ* intensities similar to and slightly higher than previously reported I_{SPTA}
- 7 values of up to 4.4 W/cm² in humans, 9.5 W/cm² in macaques, and 6.7 W/cm² in sheep (W.
- 8 Lee, Chung, et al. 2016; Verhagen et al. 2019; W. Lee, Lee, et al. 2016). The study in sheep
- 9 reported microhemorrhage on H&E-stained tissue following 500 or more bursts of
- 10 neuromodulation (300 ms long burst duration repeated in 1 second intervals at 50% duty cycle)
- at 3.3-5.7 W/cm², but not at 6.7 W/cm² I_{SPTA} . Of fifteen publications assessing histology after
- 12 neuromodulation, this was the only one to report abnormal findings, as summarized in a recent
- 13 review of the ultrasound neuromodulation literature (Blackmore et al. 2019). However,
- 14 because these foci of microhemorrhage were identified 4-64 days following treatment, with an
- absence of concurrent parenchymal reaction, we speculate that this finding may in fact be a
- 16 post-mortem artifact.
- 17 In our study, repeated FUS neuromodulation and MR-ARFI sonications to the same focal spot
- 18 location, either within one session or on multiple days, at various intensity levels, were not
- 19 accompanied by histologic damage. We evaluated histology following a similar
- 20 neuromodulation FUS protocol as Lee et al. In macaques, there was no tissue damage following
- 500 bursts at tissue locations receiving intensities of 0.4, 1.6, 6.4, and 25.8 W/cm² I_{SPTA} .
- 22 Sonications of between 240 and 4800 bursts per location at intensity levels ranging from 0.6
- and 13.8 W/cm² I_{SPTA} did not result in pre-mortem damage in sheep. Furthermore, we
- evaluated histology from locations receiving between 128 and 8192 MR-ARFI bursts at a given
- intensity level, ranging from 5.6 and 26.5 W/cm² I_{SPTA} , and found no pre-mortem damage from
- 26 either H&E- or TUNEL-stained tissue. One limitation of this study is that we did not detect tissue
- 27 damage with either MR-ARFI or neuromodulation FUS.
- 28 Skull bone absorbs and dephases ultrasound which introduces a risk of cortical heating, and has
- 29 been demonstrated to contribute to variations in FUS treatment across patients (Vyas et al.
- 30 2016). In our study, hydrophone measurements through *ex vivo* sheep skull caps resulted in a
- 31 range of estimated *in situ* intensities, even when similar acoustic power levels were applied (Fig.
- 4). Particular attention has been paid to thermal rise during neuromodulation, and a recent
- retrospective study has reported a simulated cortical temperature rise of 7°C caused by skull
- 34 heating during preclinical neuromodulation (Constans et al. 2018). Several contemporary
- 35 neuromodulation studies in humans have included assessments that no significant temperature
- rise in the brain is expected from skull heating with their protocols (Legon et al. 2014; Mueller
- 37 et al. 2016; Ai et al. 2018; Legon, Ai, et al. 2018; Verhagen et al. 2019; Attali et al. 2019). We did
- 38 not observe signs of cortical tissue damage due to skull heating in the rhesus macaque or sheep
- 39 studies, which is supported by findings in a recent study of MR temperature monitoring and
- 40 MR-ARFI in a rhesus macaque (Ozenne et al. 2020). Prior to treatment, simulations could be
- 41 used to optimize FUS parameters to achieve a desired *in situ* intensity, and reduce the risk of
- 42 tissue heating near bone (Mueller et al. 2016, 2017; Constans et al. 2018).

Conclusions 1

- 2 The transcranial focused ultrasound protocols and equipment tested here did not result in pre-
- 3 mortem tissue damage in rhesus macaques or sheep. Our study examined a range of
- 4 experimental parameters including number of focal spot locations, number of FUS bursts
- 5 applied to each spot, timing between FUS sessions, and applied acoustic intensity, exceeding
- 6 the levels previously evaluated in other studies. Furthermore, we demonstrate that
- 7 extravascular red blood cells may occur in extracted tissue whether or not focused ultrasound is
- 8 applied. Results underscore the importance of selecting appropriate euthanasia timepoints and
- 9 including experimental controls when interpreting histologic findings.

Acknowledgements 10

- The authors would like to thank Karla and Kevin Epperson for help with MRI, Benjamin Franco 11
- 12 for help with sheep, Rachelle Bitton for help with MR-ARFI, Patrick Ye for help with hydrophone
- 13 measurements, Jarrett Rosenberg for help with analyses, Megan Albertelli for help with rhesus
- 14 macaques, Adrienne Mueller for rhesus macaque perfusions and tissue harvesting, Elias Godoy
- 15 for sheep tissue harvesting, the Stanford Comparative Medicine Animal Histology Service
- 16 Center for slide processing, and Insightec Ltd. for research support. This work was supported by
- 17 NIH T32 EB009653, T32 CA009695, R01 MH111825, R01 EB019005, K99 NS100986.
- 18

Figure Captions 19

- 20 Figure 1. Summary of rhesus macaque study parameters. (a) Inclusion characteristics, survival
- 21 time, and number of histologic samples evaluated for left (L) and right (R) hemispheres. (b)
- 22 Illustration of rhesus macaque transducer positioning and (c) grid of focused ultrasound
- 23 sonication in the visual cortex, where each location corresponds to estimated in situ spatial
- 24 peak-temporal average intensity (I_{SPTA}) values of 0.4, 1.6, 6.4, and 25.8 W/cm², applied in short
- 25 bursts. Vertical spacing between FUS targets was 10 mm (NHP-1) and 15 mm (NHP-2), and
- 26 horizontal spacing was 15 mm (NHP-1) and 20 mm (NHP-2). The lower two target locations (1.6
- 27 and 25.8 W/cm² I_{SPTA}) were placed 2 mm above the inion. Three coronal histologic sections
- were obtained from each hemisphere of the visual cortex (approximate locations shown by red 28 29
- planes). The first histology plane was located near the cortical surface, the second at a depth of
- 30 approximately 4 mm, and the third at a depth of approximately 20 mm. (d) Illustration of
- 31 neuromodulation protocol comprising 500 FUS bursts.
- 32 Figure 2. Summary of sheep study parameters. (a) Sheep inclusion characteristics. The two
- 33 sheep in the control group underwent MRI and anesthesia but no FUS. The eleven sheep that
- 34 underwent FUS were subdivided into acute (euthanized zero days after FUS study), delayed
- 35 (euthanized four to seven days after FUS study), repeated (underwent multiple FUS sessions,
- 36 and euthanized four days after the last FUS study), and high dose groups (underwent prolonged
- 37 MR-ARFI applications at one location on the last day of study). Days of survival following the
- 38 first (left-most) and subsequent days of study are reported in split columns where applicable,

- 1 for MRI without FUS (unshaded cells) and MRI with FUS sessions (shaded cells). The number of
- 2 evaluated histologic sections is directly related to the number of FUS targets per sheep. (b)
- 3 Sheep transducer positioning and (c) exemplary focused ultrasound sonication locations (6
- 4 locations shown; red circles) shown on axial T2-weighted MRI (cropped to show detail).
- 5 Histologic sections were obtained from each location targeted with focused ultrasound and
- 6 additionally from planes approximately 3 mm rostral and caudal to targeted locations (18
- 7 sections shown; dashed lines). Illustration of (d) MR-ARFI focal spot localization and (e-g)
- 8 neuromodulation FUS protocols. Protocols comprised (d) 128, (e) 120 and (f-g) 600 FUS bursts.
- 9 Figure 3. *In vivo* sheep study parameters. FUS applied acoustic power over time for each
- 10 animal. Timing spans the total MRI and FUS session. Each cell represents a one minute interval,
- 11 with color coding to indicate non-zero FUS acoustic powers. Empty cells indicate no FUS.
- 12 Figure 4. *In vivo* sheep study parameters. (a,d) Range of applied acoustic powers and estimated
- 13 *in situ* (b,e) peak pressure and (c,f) spatial peak temporal average intensity for MR-ARFI and
- 14 neuromodulation, respectively. Total number of FUS bursts applied to each (g) MR-ARFI and (h)

15 neuromodulation location, where animal number is reported below each bar cluster. Individual

- 16 bars represent unique sonication locations, and bar height indicates number of FUS bursts
- 17 delivered to that location.
- 18 Figure 5. Distribution of the number of FUS bursts applied to each location with respect to the
- 19 estimated *in situ* (a) peak pressure and (b) intensity of each sonication. MR-ARFI sonications
- 20 (circles) were estimated to have *in situ* peak pressure between 1.7 and 3.6 MPa, which, due to
- 21 the short 16 ms sonication times, corresponded to between 5.6 and 26.5 W/cm² I_{SPTA} .
- 22 Neuromodulation sonications (triangles) were estimated to have peak *in situ* pressure between
- 23 0.25 and 0.9 MPa, corresponding to 0.6 and 13.8 W/cm² I_{SPTA} . The color scale indicates the
- number of locations at which each combination of *in situ* pressure or intensity and number of
- 25 FUS bursts was observed. Blue rectangles indicate the range of parameters reported in human
- 26 neuromodulation studies.
- 27 Figure 6. Focal spot targeting and visualization. (a) Prescribed focal spot is indicated by red
- 28 cross hairs drawn on T2-weighted MRI. (b) Tissue displacement at the focal spot is shown as an
- 29 overlay on the MR-ARFI magnitude image. Stray pixels in the displacement map outside the
- 30 brain are artifact due to slight changes between two MR-ARFI acquisitions.
- 31 Figure 7. Prevalence of histologic findings within *in vivo* sheep study. The percentage of sections
- 32 in which histologic findings were observed are reported for each animal by hemisphere (L and
- R; animal number listed at the top of each column). The number of histologic sections
- evaluated are reproduced from Fig. 2(a) for convenience. Green boxes indicate hemispheres
- 35 where focused ultrasound was applied (all other boxes are internal controls or experimental
- 36 controls). Meningeal and rare perivascular red blood cell extravasation were common histologic
- 37 findings across all study groups, independent of whether any FUS was applied or which
- 38 hemisphere was sonicated (in the case of FUS application). Necrosis, macrophage infiltration,
- 39 red blood cell engulfment (erythrophagocytosis), and intracellular red blood cell breakdown

1 (hemosiderin-laden macrophages), which would be expected to accompany true pre-mortem

- 2 tissue damage, were not observed.
- 3 Figure 8: Summary of parenchymal red blood cell extravasation foci in H&E-stained sheep brain
- 4 tissue slides. The number of foci per slide are shown for tissue taken from hemispheres without

5 FUS (blue dots) and hemispheres with FUS (yellow dots) for each study group where applicable.

- 6 Bars indicate mean and standard error.
- 7 Figure 9. Post-mortem perivascular and meningeal red blood cell extravasation does not differ
- 8 across sheep treatment groups. Randomly scattered small volumes of extravasated red blood
- 9 cells (black arrows) were identified adjacent to blood vessels within the neural parenchyma (a-
- 10 g) and throughout the meninges (h-n) regardless of ultrasound exposure. Black outlines indicate
- 11 blood vessel walls and delineate intravascular from extravascular red blood cells. No red blood
- 12 cell extravasation was observed at parenchymal locations targeted with FUS. No associated pre-
- 13 mortem tissue reactions (i.e., red blood cell engulfment (erythrophagocytosis), red blood cell
- 14 breakdown (hemosiderosis), necrosis, or edema) were identified in any of the examined
- 15 sections. Hematoxylin and eosin, scale bar = 50 μ m.
- 16 Supplemental Figure 1. Histologic findings within in vivo NHP study. No histologic lesions were
- 17 identified in NHP-1 (a-d) or NHP-2 (e-h). Representative normal cortical tissue is shown from
- 18 FUS targeted regions corresponding to those shown in Figure 1. Hematoxylin and eosin, scale
- 19 bar = 50 μ m.
- 20 Supplemental Figure 2. TUNEL staining in sheep in the high dose FUS group. Sheep 11 (a), 12
- 21 (b), and 13 (c) were TUNEL-negative at the targeted site of prolonged MR-ARFI repetitions.
- 22 Figure d demonstrates apoptotic dark-brown, nuclear TUNEL-positivity (arrows) within the
- small intestinal epithelium of mice having undergone irradiation. TUNEL, scale bar = 50 μ m.

24 References

25

Ai, Leo, Priya Bansal, Jerel K Mueller, and Wynn Legon. 2018. "Effects of Transcranial Focused
Ultrasound on Human Primary Motor Cortex Using 7T fMRI: A Pilot Study." *BMC Neuroscience*

- 27 Ultrasound28 19 (1): 56.
- 29 Attali, David, Alexandre Houdouin, Mickael Tanter, and Jean-François Aubry. 2019. "Thermal
- 30 Safety of Transcranial Focused Simulation in Human: Retrospective Numerical Estimation of
- 31 Thermal Rise in Cortical and Subcortical Simulation Setups." In 19th International Symposium on
- 32 Therapeutic Ultrasound, Barcelona.
- 33 Auboiroux, Vincent, Magalie Viallon, Joerg Roland, Jean-Noël Hyacinthe, Lorena Petrusca, Denis
- R Morel, Thomas Goget, et al. 2012. "ARFI-Prepared MRgHIFU in Liver: Simultaneous Mapping
- 35 of ARFI-Displacement and Temperature Elevation, Using a Fast GRE-EPI Sequence." *Magnetic*
- 36 *Resonance in Medicine* 68 (3): 932–46.
- 37 Bitton, Rachel R, Elena Kaye, Frederick M Dirbas, Bruce L Daniel, and Kim Butts Pauly. 2012.
- 38 "Toward MR-Guided High Intensity Focused Ultrasound for Presurgical Localization: Focused

- Ultrasound Lesions in Cadaveric Breast Tissue." *Journal of Magnetic Resonance Imaging* 35 (5):
 1089–97.
- 3 Blackmore, Joseph, Shamit Shrivastava, Jerome Sallet, Chris R Butler, and Robin O Cleveland.
- 2019. "Ultrasound Neuromodulation: A Review of Results, Mechanisms and Safety." Ultrasound
 in Medicine & Biology.
- 6 Chaplin, V, MA Phipps, SV Jonathan, WA Grissom, PF Yang, LM Chen, and CF Caskey. 2019. "On
- 7 the Accuracy of Optically Tracked Transducers for Image-Guided Transcranial Ultrasound."
- 8 International Journal of Computer Assisted Radiology and Surgery, 1–11.
- 9 Constans, Charlotte, Philippe Mateo, Mickaël Tanter, and Jean-François Aubry. 2018. "Potential
- 10 Impact of Thermal Effects During Ultrasonic Neurostimulation: Retrospective Numerical
- 11 Estimation of Temperature Elevation in Seven Rodent Setups." *Physics in Medicine & Biology* 63
- 12 (2): 025003.
- 13 Dallapiazza, Robert F, Kelsie F Timbie, Stephen Holmberg, Jeremy Gatesman, M Beatriz Lopes,
- 14 Richard J Price, G Wilson Miller, and W Jeffrey Elias. 2017. "Noninvasive Neuromodulation and
- 15 Thalamic Mapping with Low-Intensity Focused Ultrasound." *Journal of Neurosurgery*, 1–10.
- 16 Deffieux, Thomas, Youliana Younan, Nicolas Wattiez, Mickael Tanter, Pierre Pouget, and Jean-
- 17 François Aubry. 2013. "Low-Intensity Focused Ultrasound Modulates Monkey Visuomotor
- 18 Behavior." *Current Biology* 23 (23): 2430–3.
- Finnie, J W. 2016. "Forensic Pathology of Traumatic Brain Injury." *Veterinary Pathology* 53 (5):
 962–78.
- 21 Fomenko, Anton, Clemens Neudorfer, Robert F Dallapiazza, Suneil K Kalia, and Andres M
- 22 Lozano. 2018. "Low-Intensity Ultrasound Neuromodulation: An Overview of Mechanisms and
- 23 Emerging Human Applications." Brain Stimulation.
- 24 Hameroff, Stuart, Michael Trakas, Chris Duffield, Emil Annabi, M Bagambhrini Gerace, Patrick
- 25 Boyle, Anthony Lucas, Quinlan Amos, Annemarie Buadu, and John J Badal. 2013. "Transcranial
- 26 Ultrasound (Tus) Effects on Mental States: A Pilot Study." Brain Stimulation 6 (3): 409–15.
- 27 Holbrook, Andrew B, Pejman Ghanouni, Juan M Santos, Yoav Medan, and Kim Butts Pauly.
- 28 2011. "In Vivo Mr Acoustic Radiation Force Imaging in the Porcine Liver." *Medical Physics* 38 (9):
 29 5081–9.
- 30 Holbrook, Andrew B, Juan M Santos, Elena Kaye, Viola Rieke, and Kim Butts Pauly. 2010. "Real-
- 31 Time MR Thermometry for Monitoring HIFU Ablations of the Liver." *Magnetic Resonance in*
- 32 *Medicine* 63 (2): 365–73.
- 33 Huang, Yuexi, Laura Curiel, Aleksandra Kukic, Donald B Plewes, Rajiv Chopra, and Kullervo
- 34 Hynynen. 2009. "MR Acoustic Radiation Force Imaging: In Vivo Comparison to Ultrasound
- 35 Motion Tracking." *Medical Physics* 36 (6Part1): 2016–20.

- Kubanek, Jan. 2018. "Neuromodulation with Transcranial Focused Ultrasound." *Neurosurgical Focus* 44 (2): E14.
- 3 Larrat, Benoît, Mathieu Pernot, Jean-François Aubry, Ervisa Dervishi, Ralph Sinkus, Danielle
- 4 Seilhean, Yannick Marie, Anne-Laure Boch, Mathias Fink, and Mickaël Tanter. 2009. "MR-
- 5 Guided Transcranial Brain HIFU in Small Animal Models." *Physics in Medicine & Biology* 55 (2):
- 6 365.
- 7 Lee, Wonhye, Yong An Chung, Yujin Jung, In-Uk Song, and Seung-Schik Yoo. 2016.
- 8 "Simultaneous Acoustic Stimulation of Human Primary and Secondary Somatosensory Cortices
- 9 Using Transcranial Focused Ultrasound." *BMC Neuroscience* 17 (1): 68.
- 10 Lee, Wonhye, Hyun-Chul Kim, Yujin Jung, Yong An Chung, In-Uk Song, Jong-Hwan Lee, and
- 11 Seung-Schik Yoo. 2016. "Transcranial Focused Ultrasound Stimulation of Human Primary Visual
- 12 Cortex." Scientific Reports 6: 34026.
- 13 Lee, Wonhye, Hyungmin Kim, Yujin Jung, In-Uk Song, Yong An Chung, and Seung-Schik Yoo.
- 14 2015. "Image-Guided Transcranial Focused Ultrasound Stimulates Human Primary
- 15 Somatosensory Cortex." *Scientific Reports* 5: 8743.
- 16 Lee, Wonhye, Stephanie D Lee, Michael Y Park, Lori Foley, Erin Purcell-Estabrook, Hyungmin
- 17 Kim, Krisztina Fischer, Lee-So Maeng, and Seung-Schik Yoo. 2016. "Image-Guided Focused
- 18 Ultrasound-Mediated Regional Brain Stimulation in Sheep." Ultrasound in Medicine and Biology
- 19 42 (2): 459–70.
- 20 Legon, Wynn, Leo Ai, Priya Bansal, and Jerel K Mueller. 2018. "Neuromodulation with Single-
- Element Transcranial Focused Ultrasound in Human Thalamus." *Human Brain Mapping* 39 (5):
 1995–2006.
- Legon, Wynn, Priya Bansal, Roman Tyshynsky, Leo Ai, and Jerel K. Mueller. 2018. "Transcranial
 Focused Ultrasound Neuromodulation of the Human Primary Motor Cortex." *Scientific Reports*8 (1): 10007.
- 26 Legon, Wynn, Tomokazu F Sato, Alexander Opitz, Jerel Mueller, Aaron Barbour, Amanda
- Williams, and William J Tyler. 2014. "Transcranial Focused Ultrasound Modulates the Activity of
 Primary Somatosensory Cortex in Humans." *Nature Neuroscience* 17 (2): 322.
- 29 Lipsman, Nir, Todd G Mainprize, Michael L Schwartz, Kullervo Hynynen, and Andres M Lozano.
- 30 2014. "Intracranial Applications of Magnetic Resonance-Guided Focused Ultrasound."
- 31 *Neurotherapeutics* 11 (3): 593–605.
- 32 Marsac, Laurent, Dorian Chauvet, Benoît Larrat, Mathieu Pernot, B Robert, Mathias Fink, Anne-
- 33 Laure Boch, Jean-François Aubry, and Mickaël Tanter. 2012. "MR-Guided Adaptive Focusing of
- 34 Therapeutic Ultrasound Beams in the Human Head." *Medical Physics* 39 (2): 1141–9.
- 35 Martin, Ernst, and Beat Werner. 2013. "Focused Ultrasound Surgery of the Brain." Current
- 36 *Radiology Reports* 1 (2): 126–35.

- 1 Maxie, M Grant. 2007. "Jubb, Kennedy & Palmer's Pathology of Domestic Animals." In
- 2 Philadelphia (PA): WB Saunders, Fifth, 300. Edinburgh: Elsevier.
- 3 McDannold, Nathan, and Stephan E Maier. 2008. "Magnetic Resonance Acoustic Radiation
- 4 Force Imaging." *Medical Physics* 35 (8): 3748–58.
- 5 Mohammadjavadi, Morteza, Pooja Gaur, Jan Kubanek, Gerry Popelka, and Kim Butts Pauly.
- 6 2019. "Transcranial Focused Ultrasound Neuromodulation of the Visual System in a Large
- 7 Animal (Sheep)." In 19th International Symposium on Therapeutic Ultrasound, Barcelona.
- 8 Monti, Martin M, Caroline Schnakers, Alexander S Korb, Alexander Bystritsky, and Paul M
- 9 Vespa. 2016. "Non-Invasive Ultrasonic Thalamic Stimulation in Disorders of Consciousness After
- 10 Severe Brain Injury: A First-in-Man Report." Brain Stimul 9 (6): 940–41.
- 11 Mueller, Jerel K, Leo Ai, Priya Bansal, and Wynn Legon. 2016. "Computational Exploration of
- 12 Wave Propagation and Heating from Transcranial Focused Ultrasound for Neuromodulation."
- 13 Journal of Neural Engineering 13 (5): 056002.
- 14 Mueller, Jerel K, Leo Ai, Priya Bansal, and Wynn Legon. 2017. "Numerical Evaluation of the Skull
- 15 for Human Neuromodulation with Transcranial Focused Ultrasound." Journal of Neural
- 16 *Engineering* 14 (6): 066012.
- 17 Naor, Omer, Steve Krupa, and Shy Shoham. 2016. "Ultrasonic Neuromodulation." Journal of
- 18 *Neural Engineering* 13 (3): 031003.
- 19 Ozenne, Valéry, Charlotte Constans, Pierre Bour, Mathieu D Santin, Romain Valabrègue, Harry
- 20 Ahnine, Pierre Pouget, Stephane Lehéricy, Jean-François Aubry, Bruno Quesson. 2020. "MRI
- 21 monitoring of temperature and displacement for transcranial focus ultrasound applications." 22 NeuroImage 204 (1): 116226
- 22 *NeuroImage* 204 (1): 116236.
- 23 Rao, Murali G, Dalbir Singh, Rakesh Kumar Vashista, and Suresh Kumar Sharma. 2016. "Dating
- of Acute and Subacute Subdural Haemorrhage: A Histo-Pathological Study." Journal of Clinical
- 25 *and Diagnostic Research: JCDR* 10 (7): HC01.
- Tyler, William J, Shane W Lani, and Grace M Hwang. 2018. "Ultrasonic Modulation of Neural
 Circuit Activity." *Current Opinion in Neurobiology* 50: 222–31.
- 28 Verhagen, Lennart, Cecile Gallea, Davide Folloni, Charlotte Constans, Daria EA Jensen, Harry
- Ahnine, Lea Roumazeilles, et al. 2019. "Offline Impact of Transcranial Focused Ultrasound on Cortical Activation in Primates." *Elife* 8: e40541
- 30 Cortical Activation in Primates." *Elife* 8: e40541.
- 31 Vyas, Urvi, Pejman Ghanouni, Casey H Halpern, Jeff Elias, and Kim Butts Pauly. 2016. "Predicting
- 32 Variation in Subject Thermal Response During Transcranial Magnetic Resonance Guided
- Focused Ultrasound Surgery: Comparison in Seventeen Subject Datasets." *Medical Physics* 43
 (9): 5170–80.
- 35 Vyas, Urvi, Elena Kaye, and Kim Butts Pauly. 2014. "Transcranial Phase Aberration Correction
- 36 Using Beam Simulations and Mr-Arfi." *Medical Physics* 41 (3).

00

a	Study group	FUS sub- category	Animal number	Weight (kg)	Survival in days following FUS	Number of histologic sections evaluated		
						L	R	
	FUS	Acute ·	NHP-1	4.6	0	3	3	
			NHP-2	4.8	0	3	3	

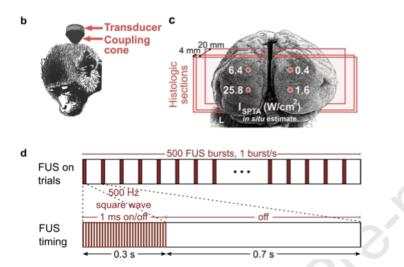

0.7 s

ournal

timing

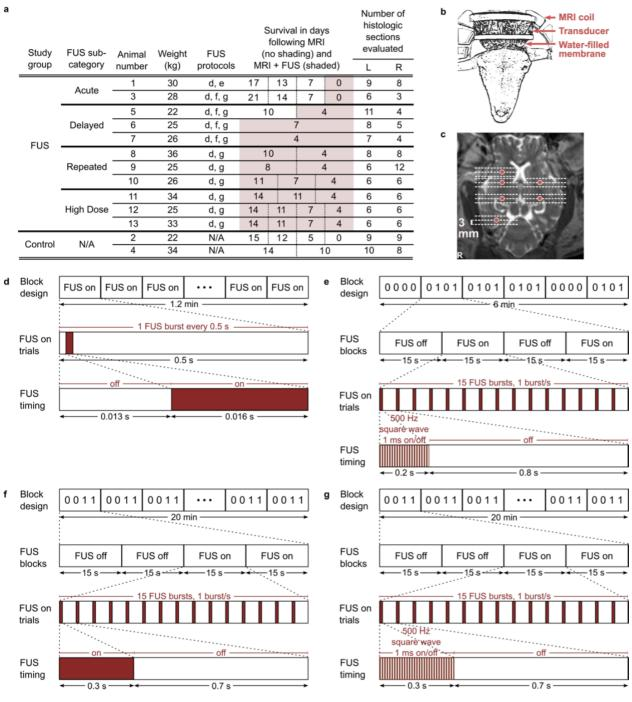

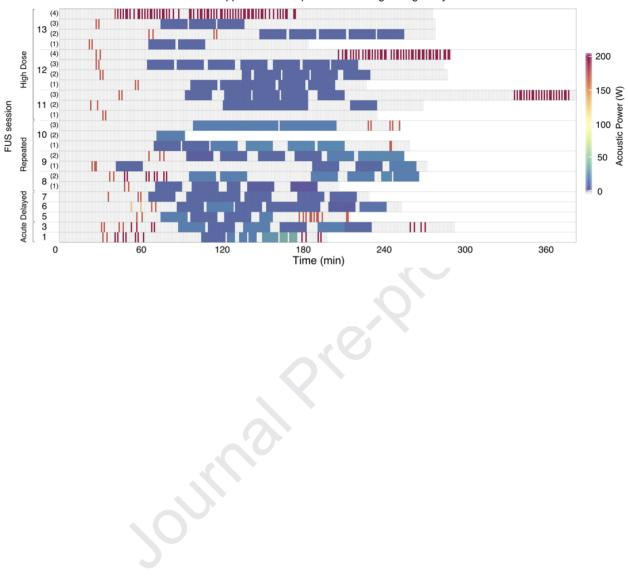

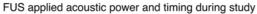

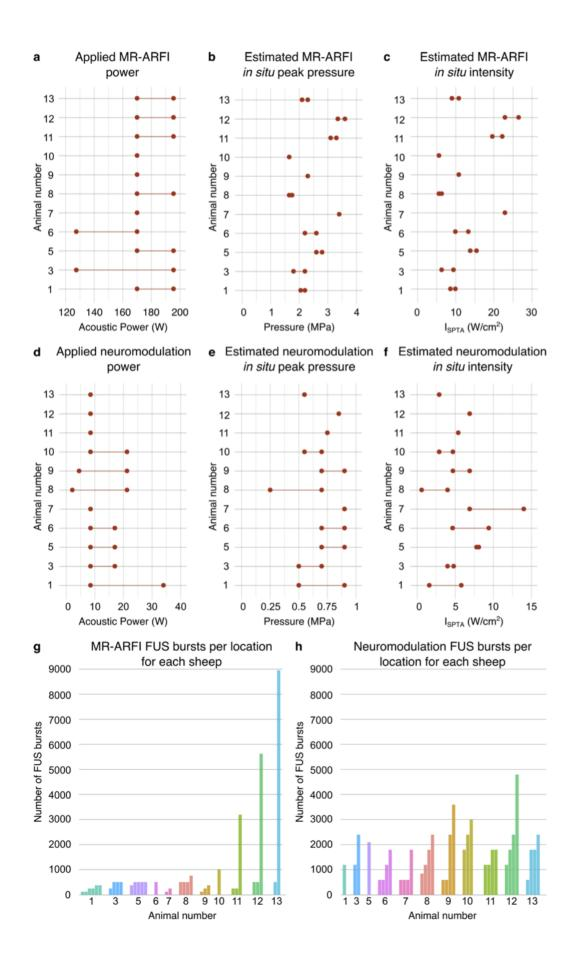

ournal Pre-proof

s.proót



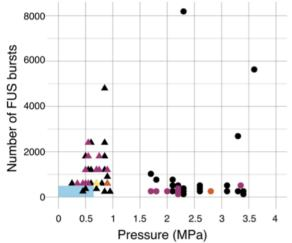

b FUS bursts per location vs estimated *in situ* intensity

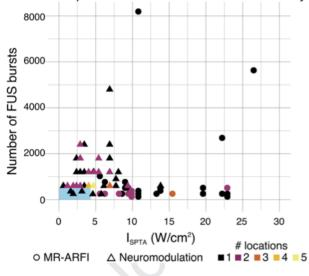

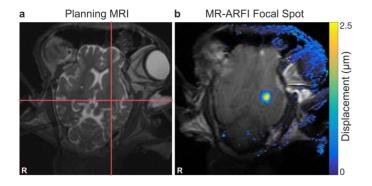

Jurnal Pression

	Acute FUS		Delayed FUS		Repeated FUS			-	High Dose FUS		Control (no FUS)		
	1	3	5	6	7	8	9	10	11	12	13	2	4
Meningeal red blood cell extravasation	L R												
Perivascular red blood cell extravasation	L R												
Red blood cell engulfment	L R												
Hemosiderin-laden macrophages	L R												
Neuronal necrosis	L R												
Number of histologic	L 9	6	11	8	7	8	6	6	6	6	6	9	10
sections evaluated	R 8	3	4	5	4	8	12	6	6	6	6	9	8
						<i>a</i>							

% of sections with positive finding

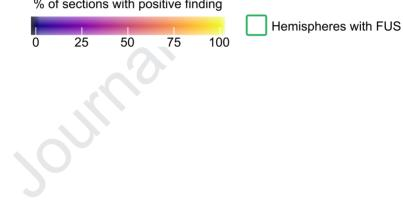

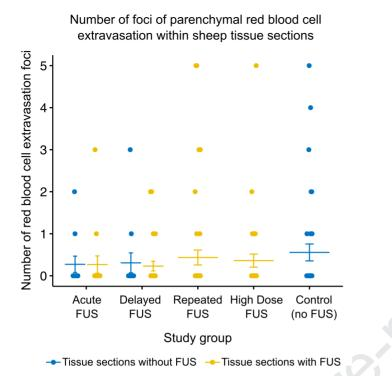

 \bigcirc

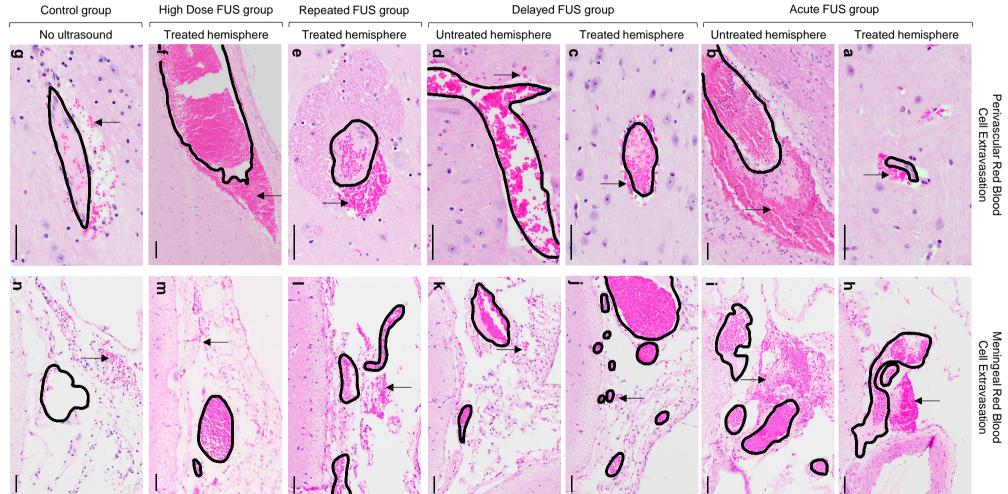

Perivascular Red Blood Cell Extravasation

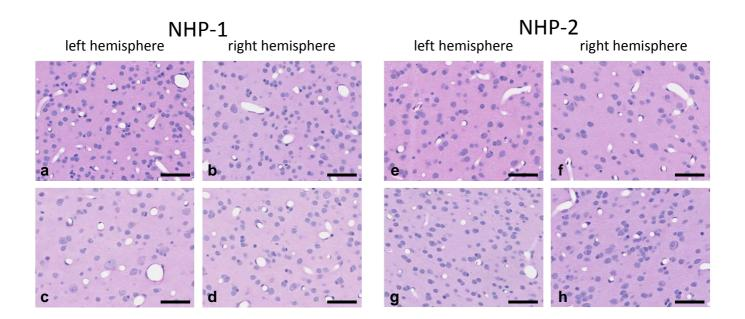

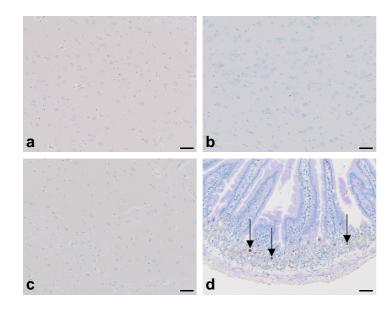

- Neuromodulation and MR-ARFI are emerging applications of focused ultrasound but their safety has not been thoroughly studied
- We study histologic safety after focused ultrasound in two large animal models, with a range of treatment parameters, and compare to untreated controls
- Our findings suggest that neuromodulation and MR-ARFI did not cause tissue damage

Journal Prevention

Pooja Gaur: Investigation, Formal analysis, Visualization, Writing - Original Draft

Kerriann M. Casey: Investigation, Writing - Original Draft

Jan Kubanek: Conceptualization, Investigation, Writing - Review & Editing

Ningrui Li: Investigation, Writing - Review & Editing

Morteza Mohammadjavadi: Investigation

Yamil Saenz: Investigation

Gary H. Glover: Conceptualization, Software, Investigation

Donna M. Bouley: Investigation, Supervision

Kim Butts Pauly: Conceptualization, Funding acquisition, Investigation, Supervision, Writing – Review & Editing

Journal Prent